

DESPITE ENORMOUS ADVANCES IN TECHNOLOGY, THE NON-HEALING WOUND REMAINS A CHALLENGE FOR ALL HEALTH CARE PROFESSIONALS. IN THE LAST ANALYSIS, SUCCESSFUL TREATMENT IS DETERMINED BY METICULOUS DEBRIDE-MENT AND FREQUENT DRESSING CHANGES. ISCHEMIA, CHRONIC PASSIVE CON-GESTION, INFECTION, MALNUTRITION, IMMUNODEFICIENCY, OLD AGE, CIGA-RETTE SMOKING, AND COAGULOPATHIES ARE BUT A FEW OF THE FACTORS THAT CONTRIBUTE TO POOR WOUND HEALING. ADVANCES IN MICROVASCULAR AND RECONSTRUCTIVE SURGERY, AS WELL AS THE USE OF GROWTH FACTORS AND BIOLOGIC DRESSINGS, HAVE ADDED NEW DIMENSIONS TO WOUND THERAPY. THE USE OF HYPERBARIC OXYGEN HAS GAINED WIDER ACCEPTANCE AS HAVE SPECIAL-IZED WOUND CENTERS THAT EMPHASIZE A MULTIDISCIPLINARY APPROACH.

WOIND HEALING IN THE 21STCENTURY VICTOR A HANSON, MD, FACS

STEM CELLS HAVE BEEN USED IN EXPERIMENTAL ANIMALS TO REPLACE DAMAGED TISSUES. CURRENTLY THEIR USE HAS BEEN APPROVED ONLY FOR BONE MARROW RESCUE OF PATIENTS RECEIVING HIGH-DOSE CHEMOTHERAPY.

GENETIC MANIPULATION OF CELLULAR MECHANISMS TO REVERSE PATHOLOG-IC CONDITIONS WILL LIKELY CHARACTERIZE WOUND HEALING IN THE 21ST CEN-TURY. ALTHOUGH THE HUMAN GENOME HAS BEEN MAPPED, A BETTER UNDER-STANDING OF HOW THE GENE FUNCTIONS WILL BE NECESSARY BEFORE SIGNIFICANT ADVANCES CAN BE REALIZED. BUT SIGNIFICANT PROGRESS IS BEING MADE. RECENTLY, RESEARCHERS IDENTIFIED THE GENE IN CANDIDA RESPONSI-BLE FOR ITS BIOFILM COATING. INHIBITION OF THIS GENE WITH LOSS OF ITS BIOFILM WOULD RENDER IT HARMLESS.

ntroduction

Minimally invasive surgery has taught us that multiple small wounds heal faster than one large one, and the patient's energy levels return to normal sooner. The mantra of our digital age is "smaller and faster is better!" However, a historical review of wound management tells a very different story.

Ambrose Pare was a French military surgeon practicing in the mid-16th century. He is often quoted as saying, "I treat the wound, but God heals it." He earned a reputation for a "kinder, gentler" approach to wound management and had some notable successes. The standard of care in his day was a hot iron and boiling oil. Regrettably his wisdom was lost in time because in the mid-19th century Civil War surgeons managed most wounds of the extremities by amputation. Although ether and chloroform had been discovered, unfortunately Lister had not as yet advanced his germ theory of disease. In field hospitals, it was not uncommon to leave knives and saws on tables in the open air, and rarely did surgeons wash their hands or change their aprons between cases. Thus most wounds became infected and the mortality of amputation was 50%.

Factors in wound healing

One thing that has not changed during the past five centuries is the four phases of wound healing: coagulation, inflammation, proliferation, and maturation. These stages are usually seamless but, should one phase be defective, a nonhealing, chronic wound may result.

Our knowledge of the factors that influence each phase has increased tremendously, as has our understanding of molecular biology, especially since the recent mapping of the human genome. For example, we now use growth factors to accelerate wound healing.^{2,3,4,5} However, despite advances in new technology, successful healing of the chronic wound still requires meticulous debridement and frequent dressing changes, and it is unlikely that compassion will become a mismatch any time soon.⁶

Malnutrition, advanced age, chemotherapy, HIV, and cortisone-suppressed inflammation are

associated with poor wound healing. While the British Navy in the 18th century did not know the critical role Vitamin C played in the proliferative phase of wound healing, thanks to James Lind (1716-1794), they were able to prevent deaths from scurvy with citrus fruits. Physiologic tissue levels of pO_2 and lysyl oxidase are necessary for the formation and polymerization of collagen. Deficits of either will delay the maturation phase and decrease wound tensile strength.^{7,8}

For years clinicians have said, "If the wound is wet, make it dry. If it is dry, make it wet!" However, recent studies comparing saline wet to dry dressings, with hydrocolloid dressings have demonstrated the fallacy of this time-honored practice.^{9,10,11} Today most health care professionals favor a moist wound environment for optimal healing, especially for the three most prevalent chronic wounds: the diabetic foot ulcer, the venous stasis ulcer, and the bed sore. Although these wounds have a complicated etiology, low-tissue oxygen tension is a common denominator.^{7,8}

The diabetic foot ulcer

Perhaps no chronic wound has as many factors responsible for non-healing as the diabetic foot ulcer.^{12,13,14,15,16,17} Roughly 7% of our population has or will have diabetes and 11 % of those will develop foot ulcers.^{18,19,20,21,22} Perhaps the single most important factor responsible for the foot ulcer is neuropathy.¹⁷ The latter is responsible for the development of the hammer toe and claw foot deformities that predispose patients to ulcerations over the metatarsal phalangeal joints of the foot.

Without sensation, the victim of a diabetic foot ulcer may have little incentive to seek medical attention. The loss of nerve function is known to interfere with the inflammatory response and thus contributes to delayed wound healing. Elevated blood sugars diminish the ability of leucocytes to kill bacteria. A study published in 1991 demonstrated that 48% of chronic diabetic foot ulcers have clinically unrecognized osteomyelitis.^{23,24}

The presence of 10⁵ bacteria per gram of tissue is associated with poor wound healing.^{25,26,27} Thus an unrecognized chronic infection is another mechanism that delays wound closure. Appropriate antibiotic therapy will stimulate wound healing very much like a growth factor.

In 20% of chronic diabetic foot ulcers arteriosclerosis is responsible for diminished tissue perfusion and lowered oxygen tension.^{28,29} Successful revascularization will determine whether or not the ulcer heals.

In the 1970s, diabetic foot registries were started in the United Kingdom and at the Emory School of Medicine. These clinics were dedicated to the multidisciplinary approach to the diabetic foot ulcer and were responsible for a 50% reduction in the amputation rate.^{30,31,32} No doubt this

The venous stasis ulcer

In the stasis ulcer, chronic passive congestion associated with venous insufficiency results in hypoxia. As mentioned above, the latter is associated with poor collagen synthesis and is aggravated by edema. Compression dressings and elevation are effective treatment for the stasis ulcer.

Improving wound healing

It is important to identify and eliminate factors that delay wound healing, such as protein calorie malnutrition, smoking, hypertension, renal failure, and poorly controlled diabetes. Using the gut to correct malnutrition is preferable to total



team approach served as a model for today's wound-care centers.

The bed sore

Pressures in skin overlying bony prominences approach 90 mm Hg, and capillary flow stops at 30 mm Hg pressure; therefore, the skin overlying the elbows, the sacrum, hips, and heels is prone to pressure hypoxia. Sensory deficits from organic brain syndromes, spinal cord injury, and peripheral neuropathy prevent the bed-sore victim from changing positions in response to local discomfort. The moisture from feces and urine macerates hypoxic skin resulting in a chronic infected ulcer. parenteral nutrition, since the former route eliminates systemic immune response syndrome.³³

Improving lung function with pulmonary bronchodilators, physiotherapy, nasal oxygen, antibiotics, and reversal of congestive heart failure will improve tissue pO_2 and thus promote wound healing. Hyperbaric oxygen corrects lowtissue oxygen tension in many chronic ulcers and, with the availability of spacious hyperbaric pressure chambers, claustrophobia is no longer a deterrent (Figure 1). People can move about and watch movies and television while their tissue oxygen tensions reach levels of 1400 mm Hg (normal is 97 mm Hg). (Figure 2)

FIGURE 1

Hyperbaric oxygen
therapy delivers high
concentrations of oxyger
to injured areas
systemically through an
enclosed pressurized
chamber.

Growth factors and stems cells may be the "new wave" in wound care technology. Currently Regranex[™] is the only FDA-approved growth factor for the treatment of diabetic foot ulcers. Fortunately, the recombinant DNA techniques used to manufacture Regranex[™] have eliminated the risk of HIV and hepatitis.

The future

Perhaps the most exciting recent experimental development in wound healing has been the use of stem cells that originate in the bone marrow and have the potential to differentiate into other cell types, tissues, and possibly organs. (See "Stem Cell Research: Medical Panacea or Moral Night-

IT IS IMPORTANT TO IDENTIFY AND ELIMINATE FACTORS THAT DELAY WOUND HEALING, SUCH AS PROTEIN CALORIE MALNUTRITION, SMOKING, HYPERTENSION, RENAL FAILURE, AND POORLY CONTROLLED DIABETES.

mare" in the July 2001 issue.) Their current approved use is to rescue the bone marrow in patients receiving high-dose chemotherapy. More to the point, reports in the literature describe successful animal experiments using stem cells to repair damaged spinal cords, secrete insulin, and replace tendon, bone, and damaged myocardi-um.^{34,35} Although the role of stem cells in wound healing is still experimental, if successful in humans, their potential would be unlimited.

In 1953, Watson and Crick described the mechanisms by which the double helix of DNA codes for a protein and passes genetic information to succeeding generations during cell division. This marked the beginning of molecular biology that reached its apotheosis with the mapping of the human genome. The latter accomplishment notwithstanding, very little is known about the mechanisms of DNA expression. Recently the gene responsible for the biofilm coating of Candida was discovered. Inhibition of this gene blocks the formation of its biofilm and converts the yeast from a lethal pathogen to a harmless flora.³⁶ The genetic manipulation of cellular mechanisms to correct a pathological condition will probably be the wave of the future.

Artificial skin consisting of neonate epithelium and intestinal submucosal cells have been approved by the FDA for application to the chronic wound.^{37,38} This skin is effective but expensive. Further studies will be needed to evaluate which combinations of growth factors, artificial skin, and hyperbaric oxygen work best and are the most cost effective. Certainly, the future of wound healing in the 21st century appears bright and exciting.

About the author

Victor A Hanson, MD, FACS, is in private general surgical practice in Atlanta, Georgia. He completed medical school, an internship, and residency training in general surgery at the University of Pennsylvania. Hanson has been a Naval flight surgeon, and worked in the departments of surgery for Upstate Medical Center in Syracuse, New York, and Thomas Jefferson University in Philadelphia, Pennsylvania. He presented a session on wound healing at AST's annual national conference in Atlanta in May.

References

- 1. Smiell JM, Wieman TJ, Steed, DL, Perry BH, Sampson AR, Schwab BH. Efficacy and safety of becaplermin (recombinant human platelet derived-growth factor-BB) in patients with nonhealing, lower extremity diabetic ulcers: a combined analysis of four randomized studies. *Wound Repair Regen*. 1999;7:335-346.
- 2. Steed DL, the Diabetic Ulcer Study Group. Clinical evaluation of recombinant plateletderived growth factor for the treatment of

lower extremity diabetic foot ulcers. *J Vasc Surg.* 1995;21:71-81.

- 3. Knighton D, Ciresi K, Fiegel V, Schumerth S, Butler E, Cerra, F. Stimulation of repair in chronic nonhealing, cutaneous ulcers using platelet-derived wound healing formula. *Surg Gynecol Obstet.* 1990;170:56-60.
- 4. Steed DL, Goslen JB, Holloway GA, Malone JM, Bunt TJ, Webster MW. Randomized prospective double-blind trial in healing chronic diabetic foot ulcers. CT-102 activated platelet supernatant, topical versus placebo. *Diabetes Care.* 1992;15:1598-1604.
- 5. Weiman TJ, Smiell JM, Su Y. Efficacy and safety of a topical gel formulation of recombi-

Randomized study in patients after major abdominal operations. *Eur J Surg.* 1992; 158:521-526.

- 9. Field FK, Kerstein MD. Overview of wound healing in a moist environment. *Am J Surg* 1994;167(lA):2S-6S.
- 10. Alm A, Hornmark AM, Fall PA, Linder L, Bergstrand B, Ehrnebo M, Madsen SM, Setterberg G. Care of pressures sores: a controlled study of the use of a hydrocolloid dressing compared with a wet saline compresses. *Acta Derm Venereol Suppl* (Stockh) 1989; 149:1-10.
- 11. Chang KW, Alsagoff S, Ong KT, Sim PH. Pressures ulcers—randomized controlled trial comparing hydrocolloid and saline gauze

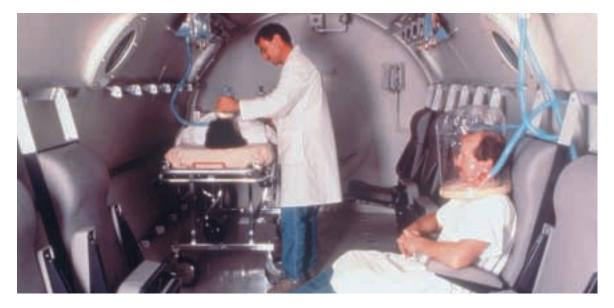

nant human platelet derived growth factor. BB (becaplermin) in patients with chronic neuropathic diabetic ulcers. *Diabetes Care*. 1998;21(5):822

- Steed DL, Donohoe D, Webster MW, et al. Effect of extensive debridement and treatment on the healing of diabetic foot ulcers. *J Am Coll Surg.* 1996;183:61-4.
- 7. Allen D, Marocci L, Scheuenstuhl H, et al: The respiratory burst of intact human neutrophils is impaired at the low oxygen tension found in wounds. *Wound Repair Regen.* 1994; 2:72.
- 8. Hartmann M, Jonsson K, Zederfeldt B: Effect of tissue perfusion and oxygenation on accumulation of collagen in healing wounds:

- dressings. *Med J Malaysia*. 1998; Dec 53:428-31.
- 12. Grunfeld C. Diabetic foot ulcers: etiology, treatment and prevention. *Adv Intern Med.* 1991;37:103-31.
- 13. Shaw JE, Boulton AIM. The pathogenesis of diabetic foot problems: An overview. *Diabetes*. 1997;46(Suppl 2):S58561.
- 14. Frykberg RG. Diabetic foot ulcerations. In: Frykberg RG (ed). *The High Risk Foot in Diabetes Mellitus*. New York, NY: Churchill Livingstone, Inc. 1991:151.
- 15. Young MJ, Veves A, Boulton AJM. The diabetic foot: Etiopathogenesis and management. *Diabetes Metab Rev.* 1993;2:109-27.

FIGURE 2

Larger hyperbaric chambers reduce the problem of claustrophobia for some patients.

- 16. Pecararo RE, Reiber GE, Burgess EM. Pathways to diabetic-limb amputation. Basis for prevention. *Diabetes Care*. 1990;13:513-521.
- 17. Frykberg RG, Livery LA, Pham H, Harvey C, Harkless L, Veves A. Role of neuropathy and high foot pressures in diabetic foot ulceration. *Diabetes Care*. 1998;21:1714-9.
- Most RS, Sinnock P. The epidemiology of lower extremity amputations in diabetic individuals. *Diabetes Care*. 1983;6:87-91.
- 19. Diabetes 1996 Vital Statistics, p. 31. American Diabetes Association, Alexandria, Virginia.
- 20. Ramsey SD, Newton K, Blough D, et al. Incidence, outcomes, and cost of foot ulcers in patients with diabetes. *Diabetes Care*. 1999;22(3):282-7.
- 21. Reiber G. The epidemiology of diabetic foot problems. *Diabetic Med.* 1996;13:56-S11.
- 22. Bild DE, Selby JV, Sinnock P, Browner WS, Braverman, P, Showstack JA. Lower extremity amputation in people with diabetes: epidemiology and prevention. *Diabetes Care*. 1989;12:24-31.
- 23.Newman LG, Waller J, Palestro CJ, et al. Unsuspected osteomyelitis in diabetic foot ulcers. Diagnosis and monitoring by leukocyte scanning with indium in 111 Oxyquinolone. JAMA. 1991;266:1246-1251.
- 24. Grayson ML, Gibbons GW, Balogh K, et al. Probing to bone in infected pedal ulcers. A clinical sign of underlying osteomyelitis in diabetic patients. *JAMA*. 1995;273:721-3.
- 25. Robson MC. Wound infection: a failure of wound healing caused by an imbalance of bacteria. *Surg Clin North Am*. 1997;77:637-650.
- 26. Hunt TK, Hopf HW. Wound healing and wound infection. *Surg Clin North Am.* 1997;77(3):587-606.
- 27. Robson MC, Stenbert BD, Heggers JE. Wound healing alterations caused by infection. *Clin Plast Surg.* 1990;17:485-492.
- 28. Hanson V, Nadijcka M, Eleazer S, and Williams B. Cost effective management of diabetic foot ulcers. Proceedings, AAAS Annual Meeting and Science 27 Innovation Exposition, Atlanta, GA, 1995.

- 29. Da Silva AF, Desgranges P, Holdsworth J, et al. The management and outcome of critical limb ischemia in diabetic patients: results of a national survey. *Diabetic Med.* 1996;13:726-8.
- 30. Davidson JK, Alogna M, Goldsmith M, Borden J. Assessment of program of effectiveness at Grady Memorial Hospital–Atlanta in educating diabetic patients. Steiner G, Lawrence PA, eds. New York: Springer-Verlag, 1981, 329-48.
- 31. Thomson FJ, Veves A, Ashe H, et al. A team approach to diabetic foot care—The Manchester experience. *Foot.* 1991;1:75-82.
- 32. Edmonds ME, Blundell MP, Morris ME, et al. Improved survival of the diabetic foot: The role of a specialist foot clinic. *Q J Med.* 1986;232:763-71.
- 33. Windsor AC, Kanwar S, Li AG, Barnes E, Gutherie JA, Spark JI, Welsh F, Guillou PJ, Reynolds JV. Compared with parenteral nutrition, enteral feeding attenuates the acute phase response and improves disease severity in acute pancreatitis. *Gut.* 1998 Mar; 42(3):431-5.
- 34. Bruder SP, Kraus KH, Goldberg VM, et al. The effect of implants loaded with autologous mesenchymal stem cells on the healing of canine segmental bone defects. *J Bone Joint Surg Am* (United States), Jul 1998, 80(7):985-96
- 35. Woo SL, Hildebrand K, Watanabe N, et al. Tissue engineering of ligament and tendon healing. *Clin Orthop*. (United States), Oct 1999, (367 Suppl) pS312-23
- 36. Reynolds TB, Fink GR. Bakers' yeast, a model for fungal biofilm formation. *Science*. (United States), Feb 2, 2001, 291(5505) 878-81
- 37. Gentzkow GD, Iwasaki SD, Hershon KS, et al. Use of Dermagraft, a cultured human dermis, to treat diabetic foot ulcers. *Diabetes Care.* 1996;19(4):350-4.
- 38. Pham HT, Rosenblum BI, Lyons TE, et al. Evaluation of a human skin equivalent for the treatment of diabetic foot ulcers in a prospective, randomized, clinical trial. *Wounds*. 1999;11(4):79-86.

Images courtesy of Perry Baromedical Corporation, Riviera Beach, FL, 800-741-4376